



Homme de 19ans

Asthmatique « connu »

Majoration de la dyspnée ++

et fièvre avec « point de coté Gauche »

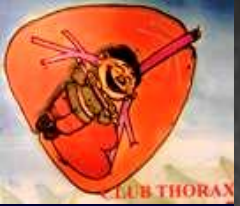

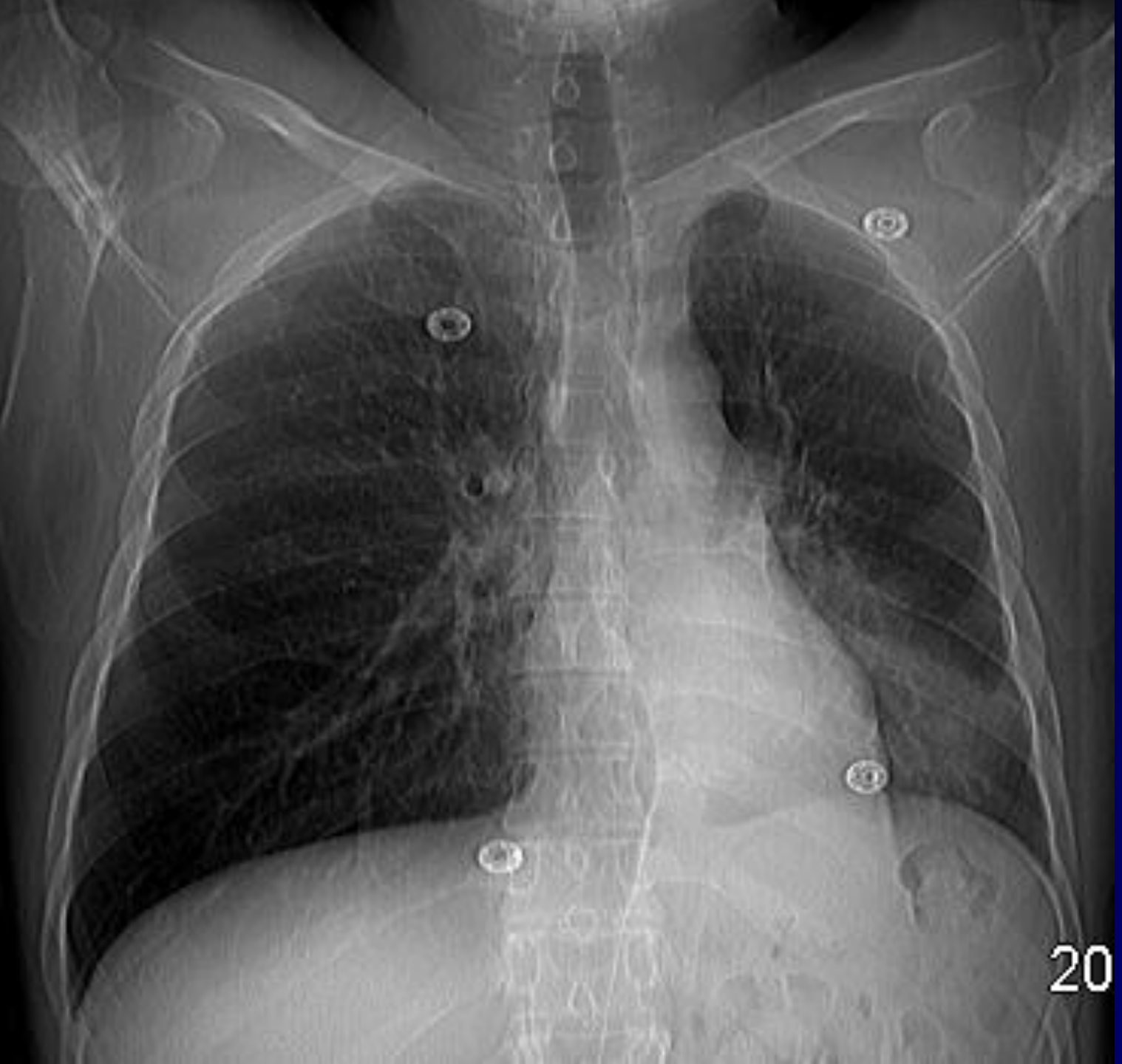

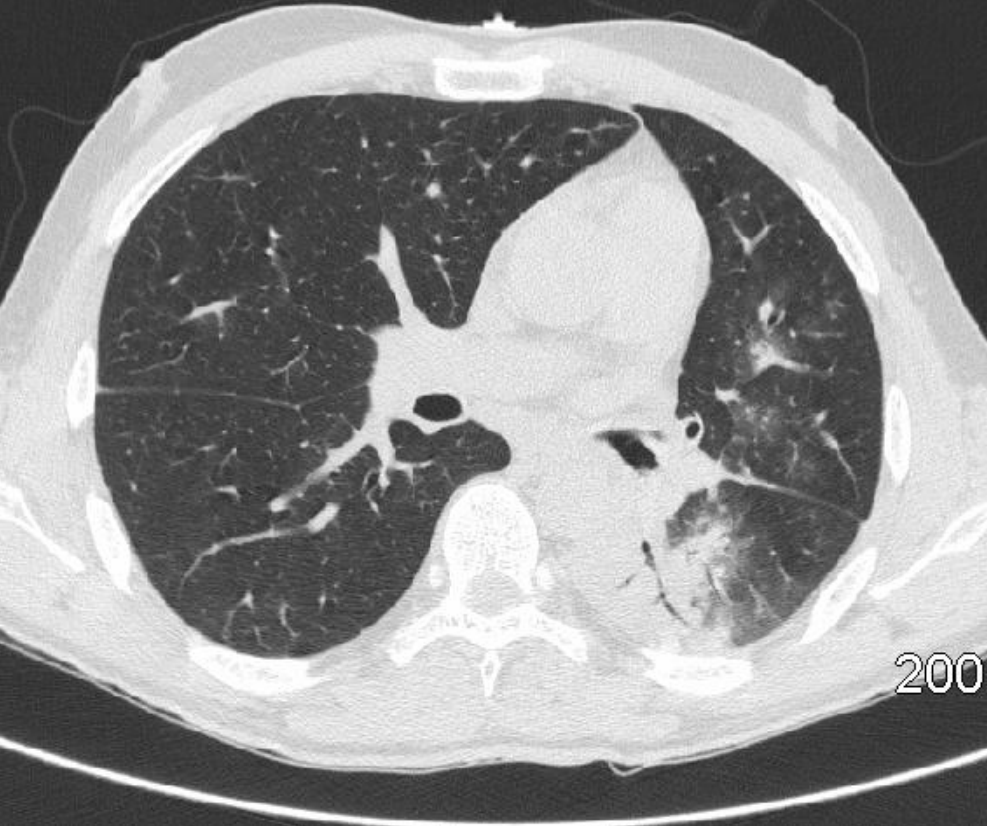

200

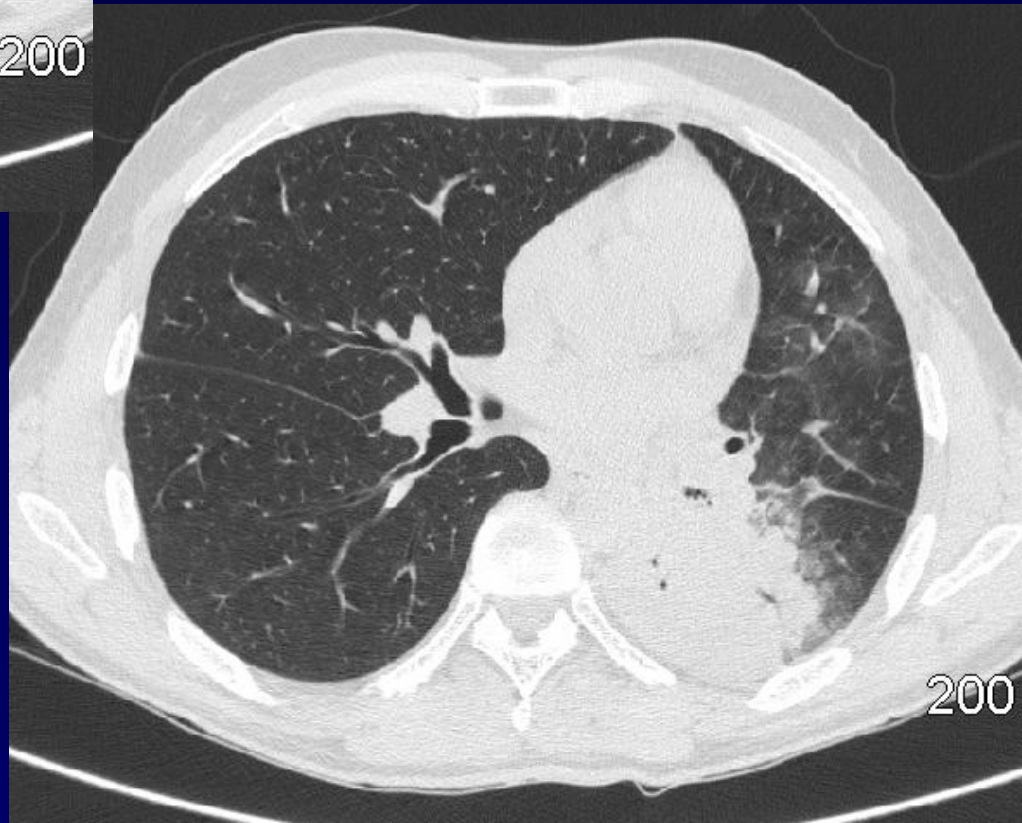

200

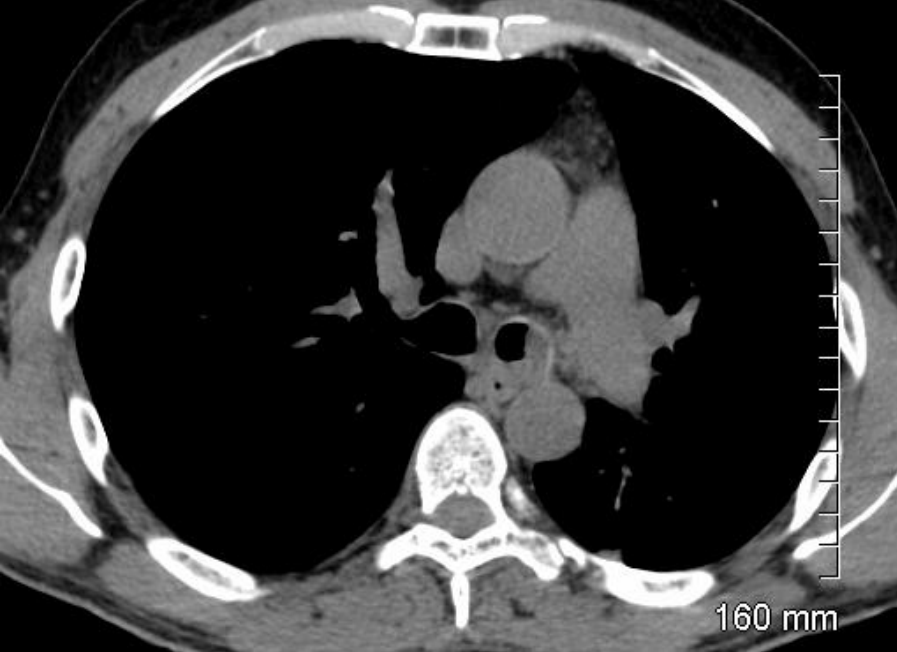

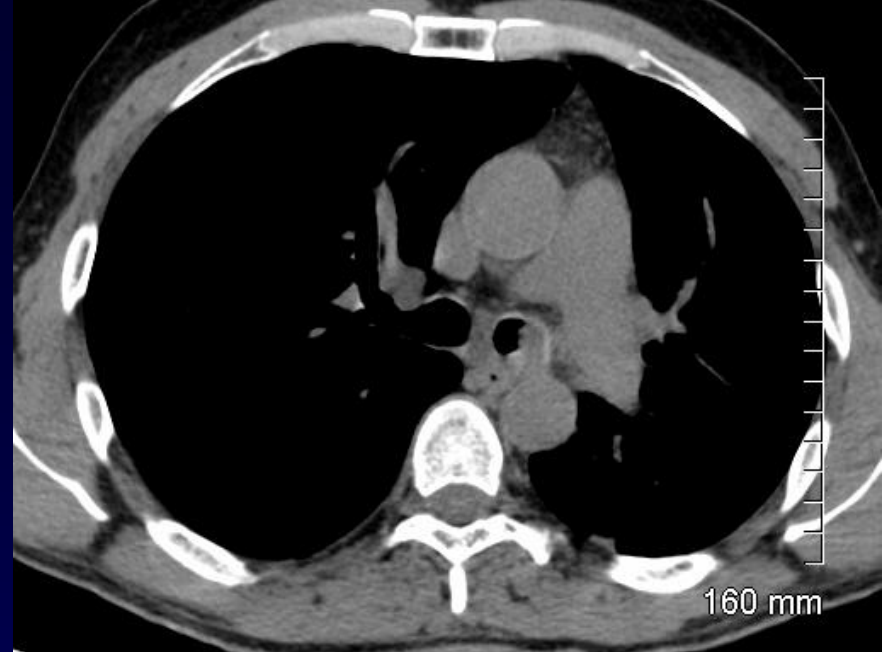

**EXPIRATION**



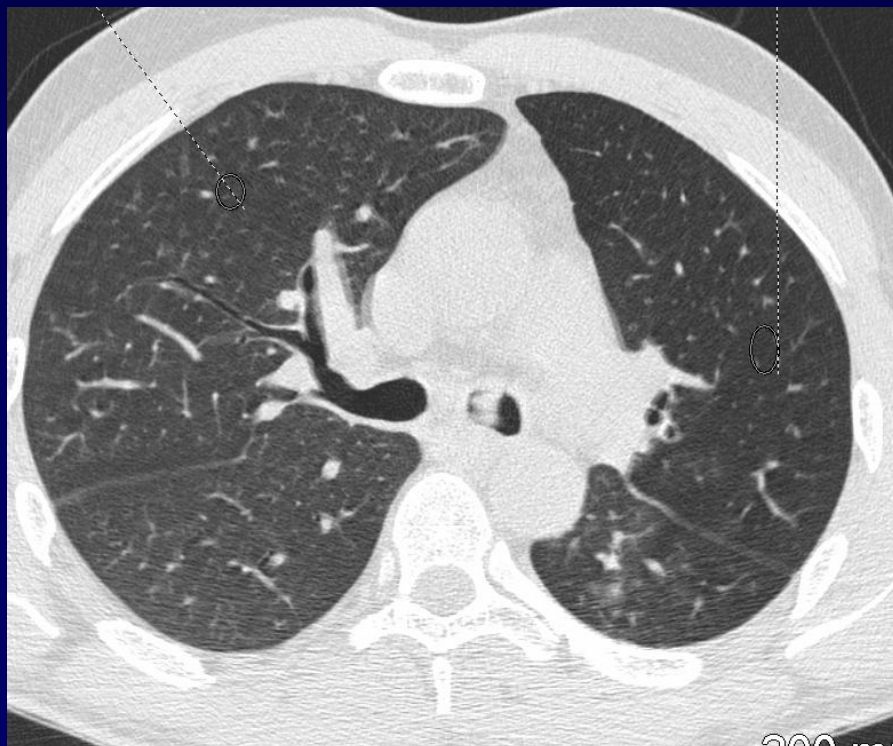

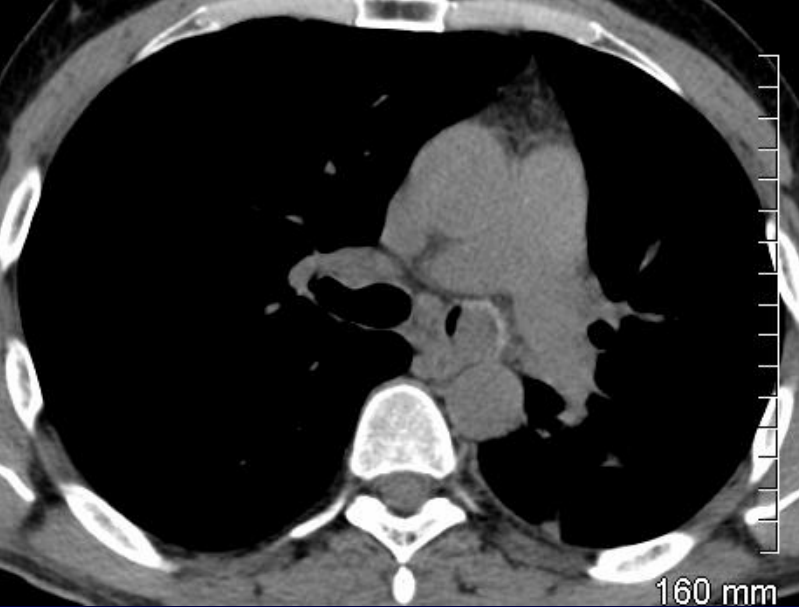

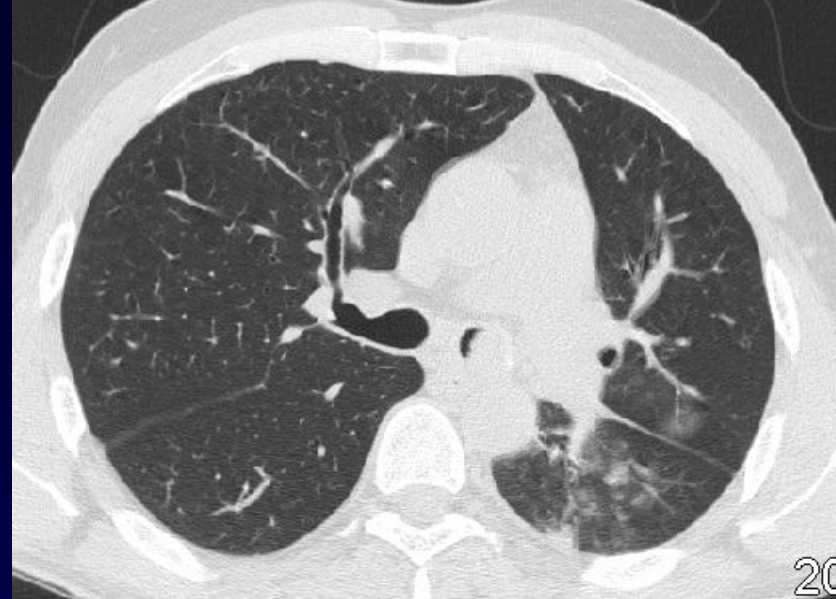

## EXPIRATION

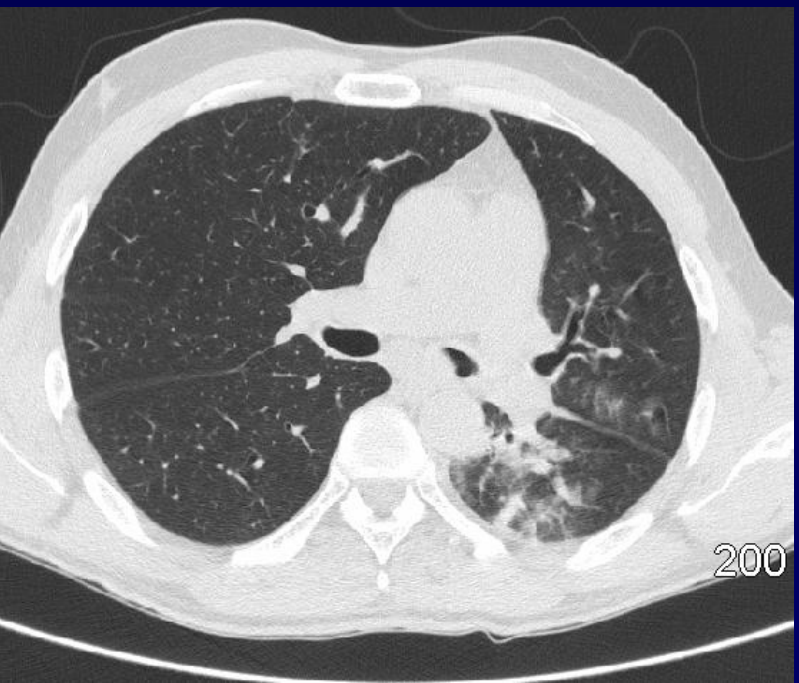

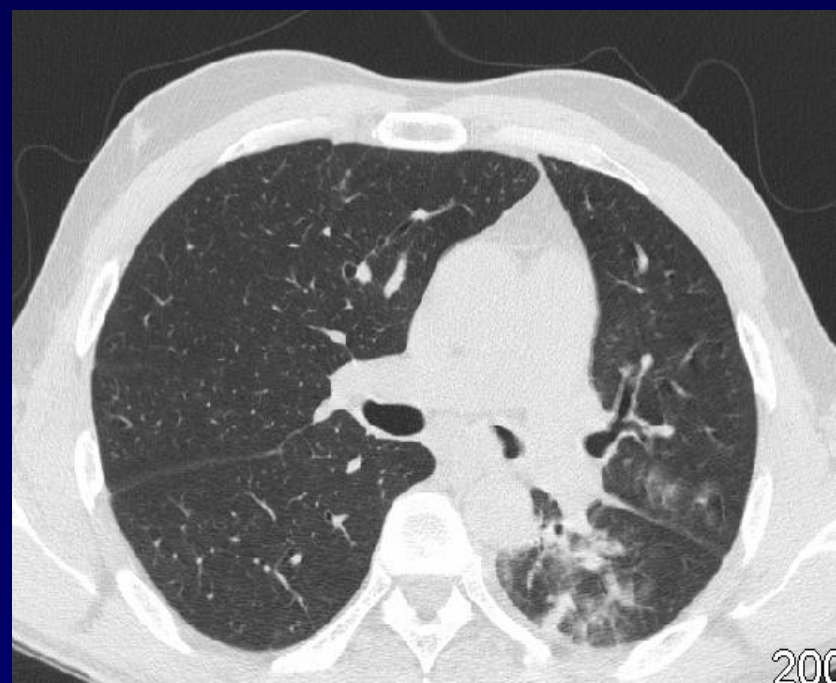

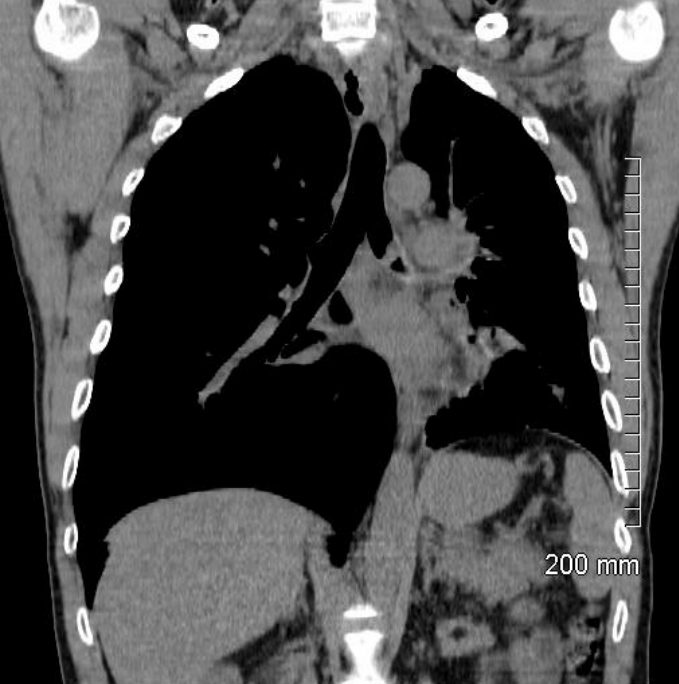

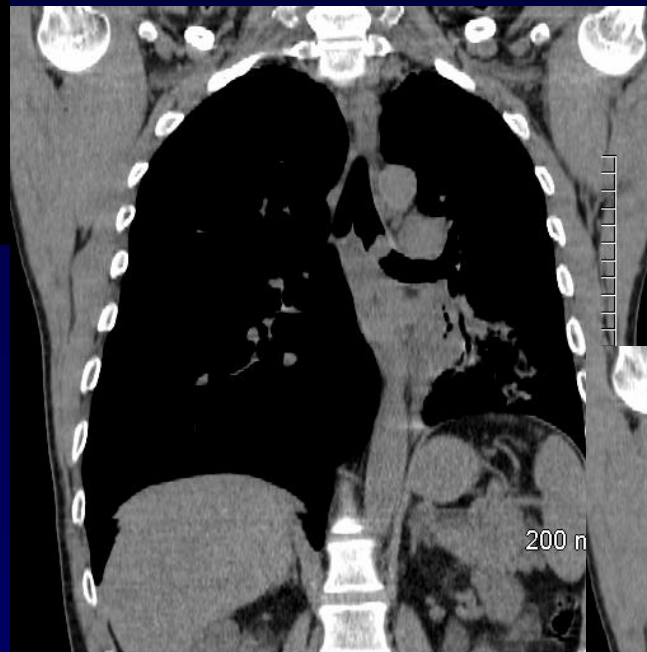

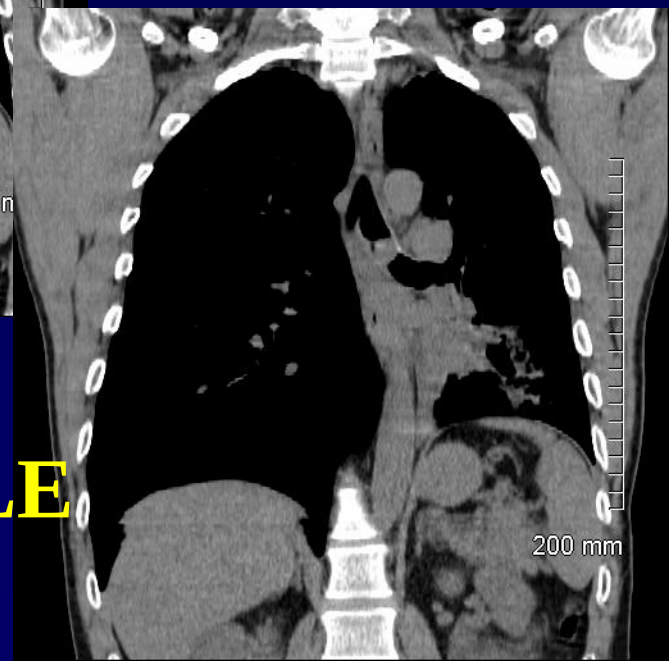

**RECONSTRUCTION FRONTALE**



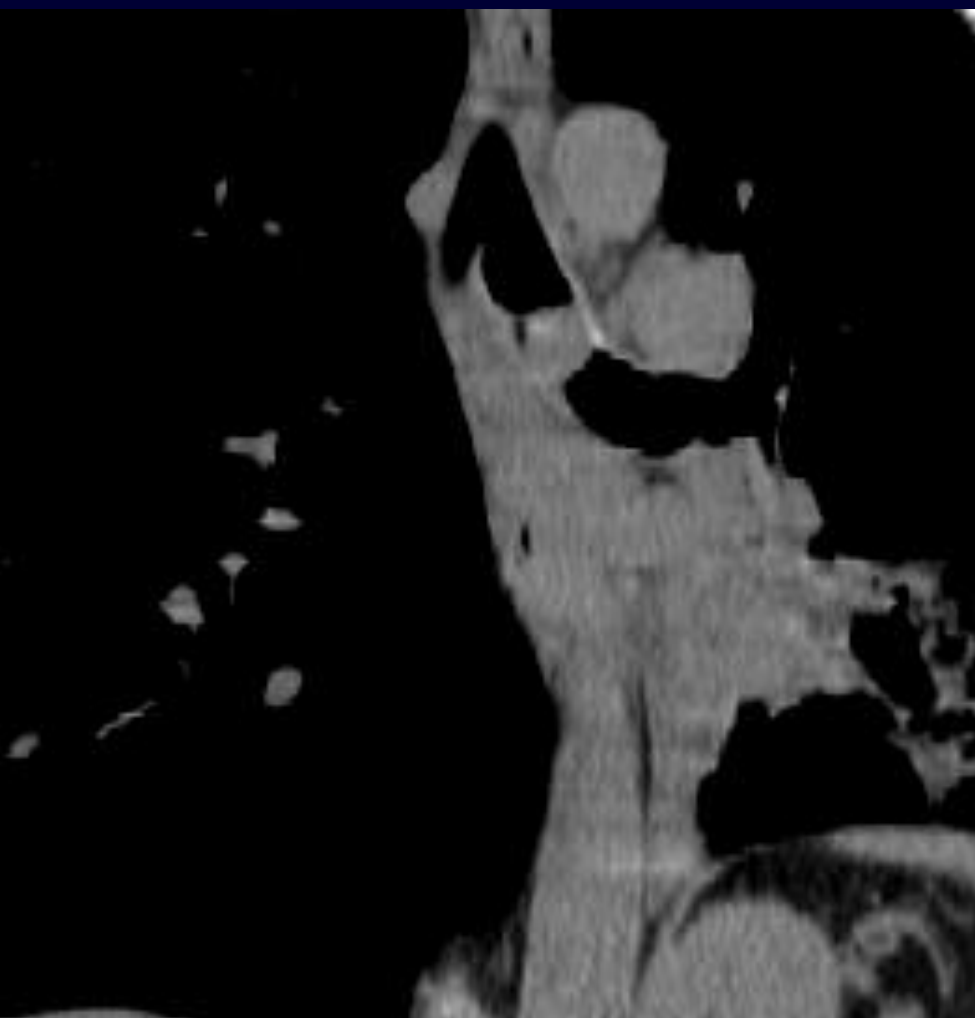

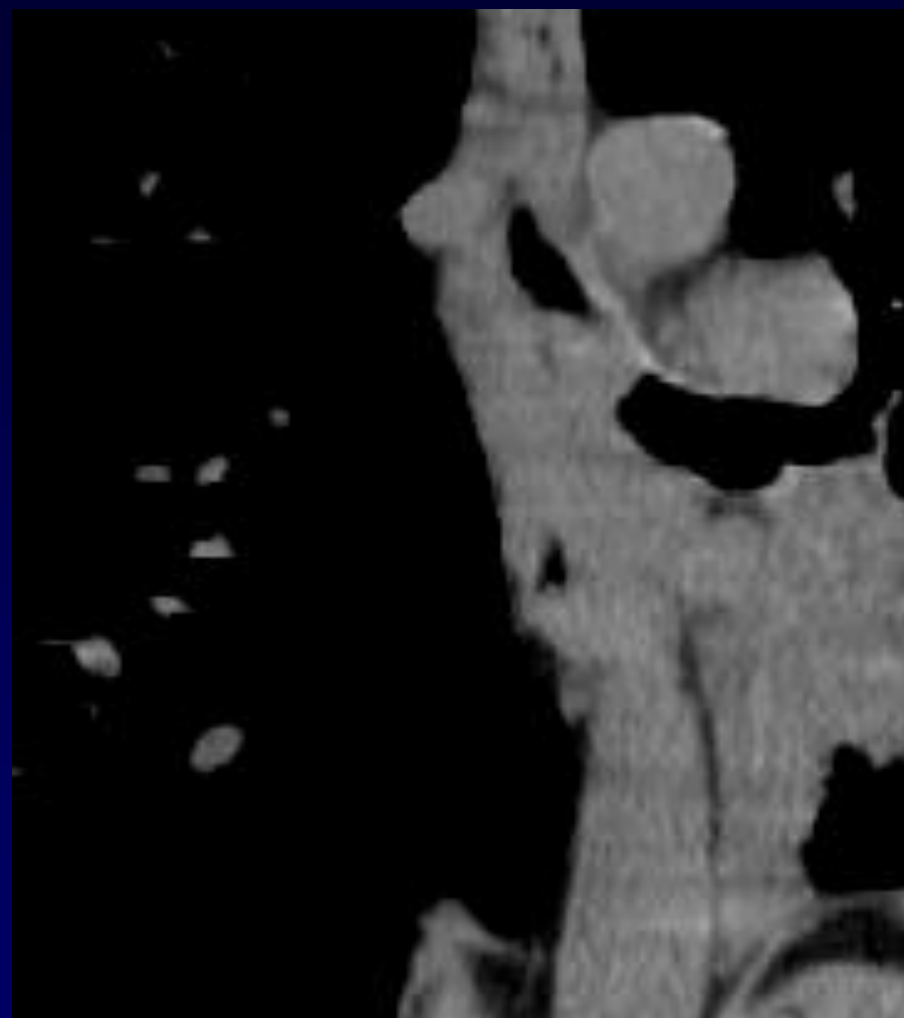

**Frontal – ZOOM**



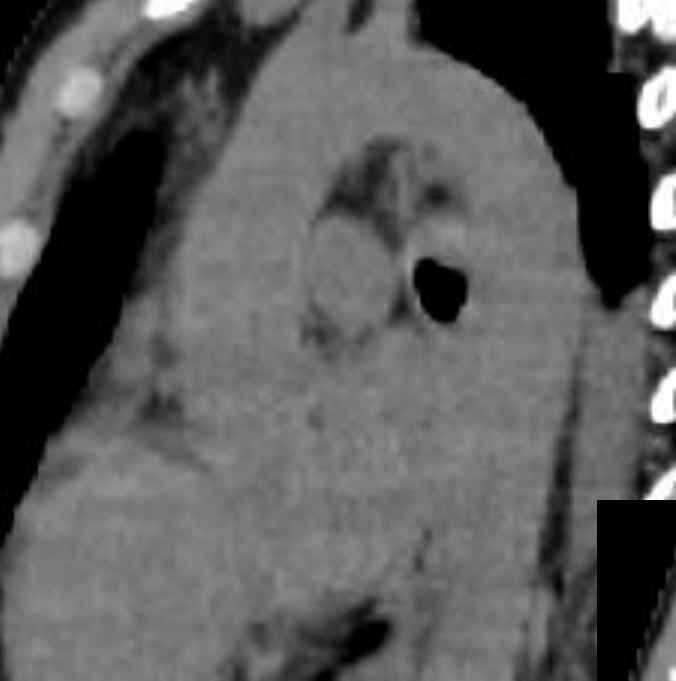

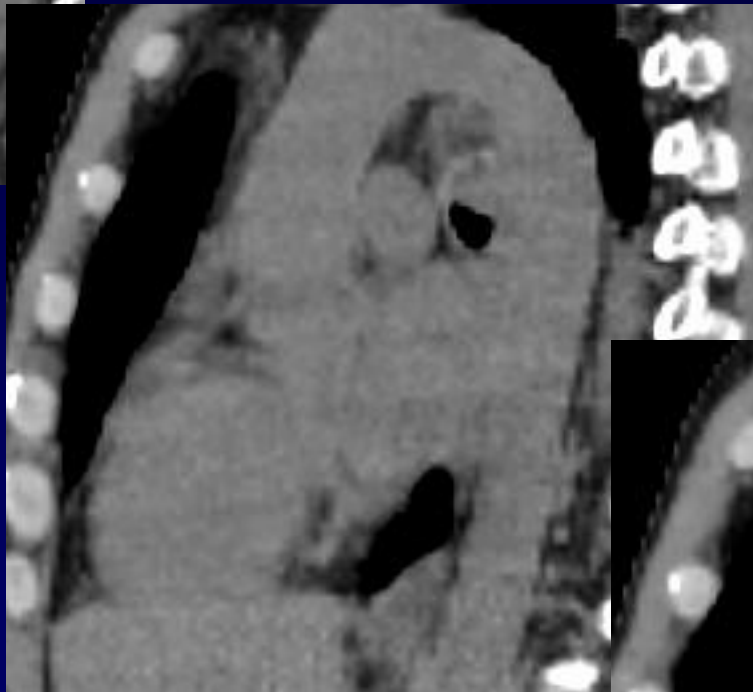

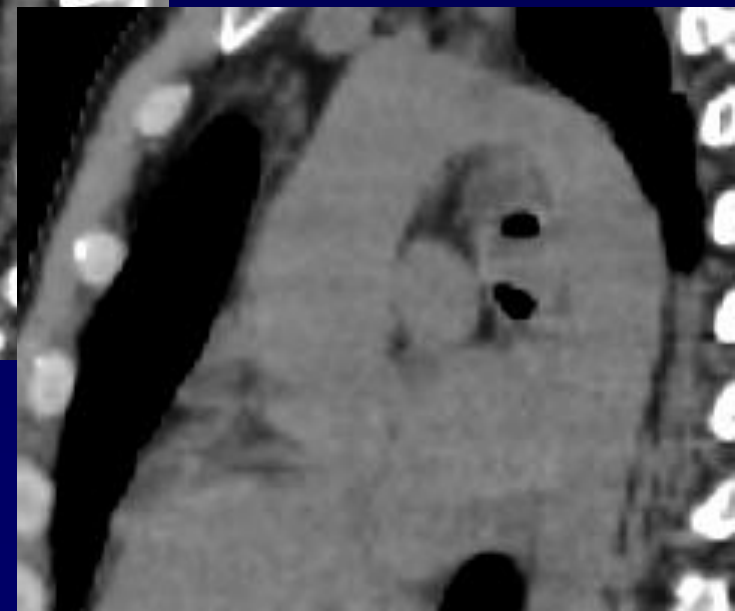

**Sagittal-ZOOM**



**DIAGNOSTIC ?**





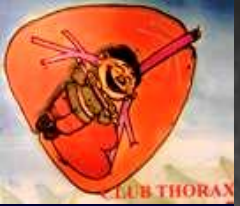

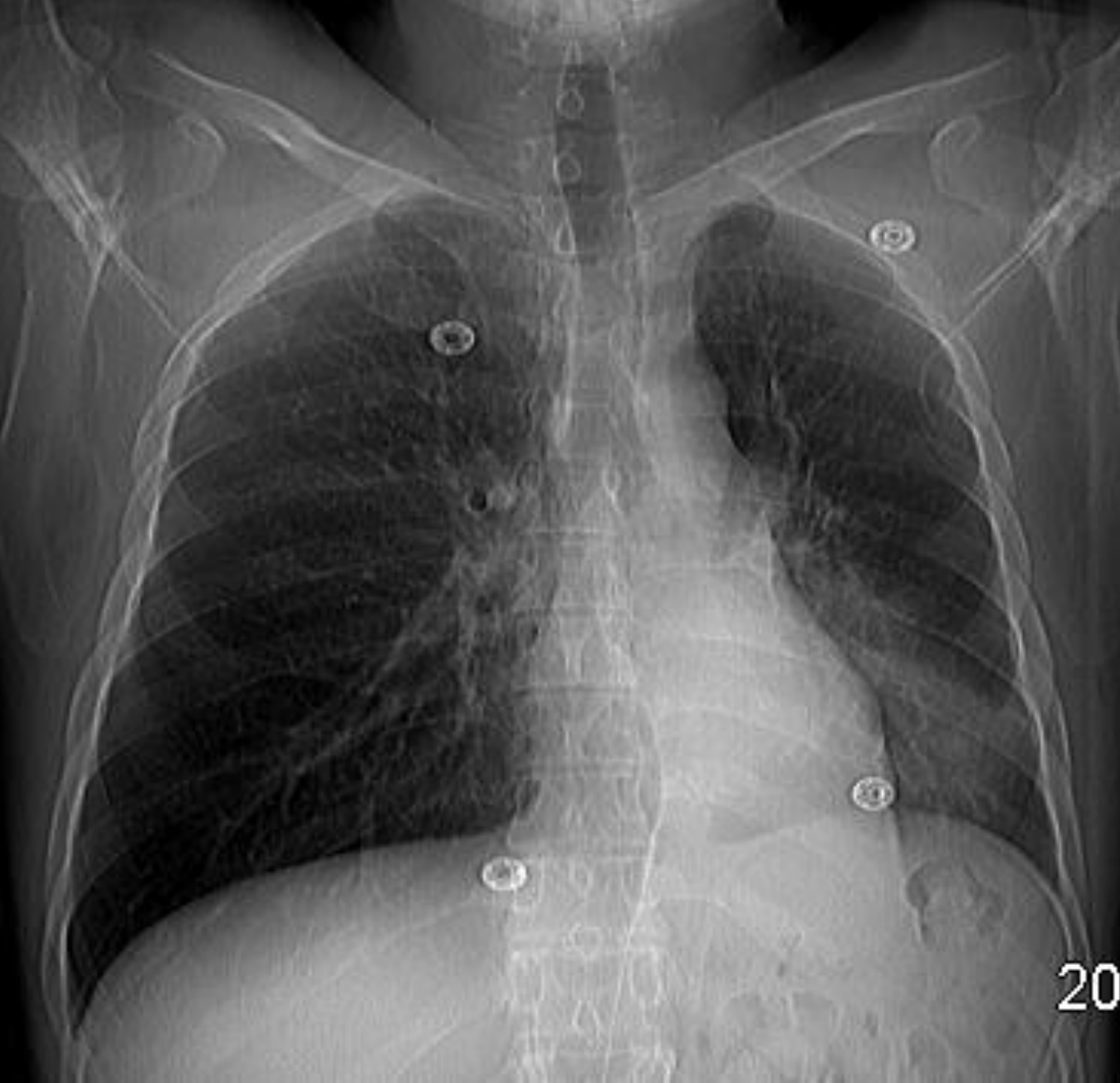

**Pneumopathie LIG post-obstructive**

**Tumeur endo-bronchique**

**Endoscopie –biopsie...puis laser...**



**DIAGNOSTIC**

**CARCINOIDE TYPIQUE**

**Laser (non total ) pour finir par :**

**RESECTION-ANASTOMOSE**

**( à faire )**



**Et l'asthme dans tout cela ??**

**DYSPNEE INSPIRATOIRE : NON ASTHME!!**